

Dermatofibroma: Signs And Symptoms, Creates, & Treatment However tell a medical professional if they're swollen for 2 weeks or even more, feel hard, grow quick, are close to your collarbone, or the skin over them is red. These, together with weight-loss, night sweats, fever, or fatigue, might be indicators of cancer cells. Dermatofibromas are firm-hard blemishes, and can differ in colour from pink to darker brown colours in darker skin types. Fairview Dermatology has the best skin specialist and staff that my husband and I have actually ever before collaborated with. From the first day Dr. Hudson has always made sure to spend top quality time with us, never hurrying, addressing any type of and all of our concerns, making us feel extremely [Body Sculpting Treatment](#) comfortable and well notified at each see. His team is likewise really helpful, educated, and understanding whenever we have needed assistance. Dr. Hudson loves what he does, and it shows the minute he strolls in the room. Getting them examined ensures you do not neglect the unusual ones that aren't. If you suddenly develop several brand-new dermatofibromas, your medical professional may advise extra evaluation to rule out underlying causes. Atypical patterns consist of erythema, bluish-green staining at the center, and chrysalis appearances. Dermatofibromas are usually solitary but may occur in larger numbers. Atypical and uncommon presentations may additionally happen in dermatofibroma. When greater than 15 are present, which is rare, several dermatofibromas are stated to be present.

After Excision

This indication is called the Fitzpatrick indication, or the 'dimpling indication,' and is not a separated symptom of a dermatofibroma, due to the fact that it develops from the tethering of the underlying skin to the blemish. Some people mention a history of moderate injury, such as an insect bite or an ingrained splinter. A dermatofibroma is most usual on the arms and legs (relatively extra typical in ladies), and when they create, they have a tendency to linger forever. A dermatofibroma elimination lotion may relieve inflammation, but complete removal is not likely due to the fact that the sore sits deeper in the skin. In selected scenarios, intralesional steroid can help reduce inflammation or density, but it's not generally provided as a definitive removal approach for dermatofibroma. High magnifying micrograph of an angiomatoid coarse histiocytoma, H&E stain.

What Are The Clinical Features Of Dermatofibroma?

- We strive to offer reputable and exact information, yet we do not assure the completeness of the content.
- When a protein called keratin plugs up your hair roots, you can get tiny sharp pimples, a problem called keratosis pilaris.
- Surgical excision is very effective at eliminating dermatofibroma though it lugs a high chance of scarring.
- They are knowledgeable, kind and they take the time to listen.
- Interestingly, they are not seen on the face extremely often.

Many individuals will actually have several dermatofibromas. A doctor can detect a dermatofibroma visually throughout a physical assessment. No unique screening is needed unless there are concerns that the area concerned might be malignant and as a result not a dermatofibroma. Therapy is not essential unless it is creating pain or is in a location in which it remains to receive trauma that creates blood loss or discomfort. Dr. Thomas is a Professional Dermatologist with specialities as a whole dermatology, skin cancer, and progressed dermatologic treatments. He also previously held a substantive professional function at Person's and St Thomas' NHS Foundation Trust fund and belongs to the Skin Tumour Unit at St John's Institute of Dermatology. You'll be analyzed by an Expert Dermatologist, who combines clinical dermatology knowledge with a cautious technique to procedural outcomes, especially for visible or cosmetically delicate locations. Cryotherapy can often flatten a sore or reduce colour, but results differ, and it may not eliminate the much deeper coarse element. If you want

the most reputable "this is gone" option, excision is normally the gold requirement. Oftentimes, a dermatofibroma seems to show up after a minor trigger, and in others, there's no noticeable reason whatsoever. At the Thomas Facility, your evaluation is consultant-led and unhurried, with a focus on exact diagnosis and natural-looking outcomes where therapy is suitable. Discover exactly how electric design supports calibration precision, gadget integrity, and client safety in critical medical care applications. That's why any uncommon or transforming sore deserves specialist assessment. While you need to not stress, you likewise must not ignore concerning signs.

Is dermatofibroma a cyst?

Dermatofibroma is a typical benign mesenchymal skin tumor. Sweat duct cyst is an unusual benign sore having squamous and glandular cells. We report an uncommon situation of a dermatofibroma bordering a sweat duct cyst of the shin.

Secondary Skin Lesions Chart

SKIN ATROPHY Thin and wrinkled skin		
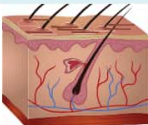

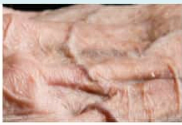

CRUST Dried fluid over injured skin		
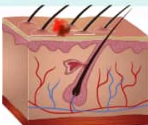

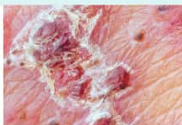

EXCORIATION Scratches with loss of top layer of skin.		
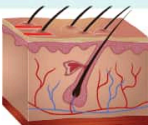

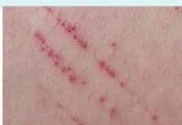

LICHENIFICATION Thick skin with prominent skin markings		
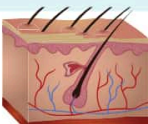

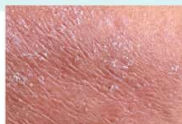

EROSION Loss of the top layer of skin		
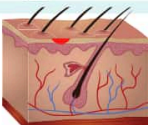

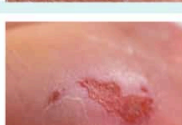

ULCER Loss of the epidermis along with part of dermis		
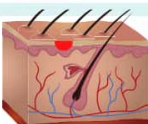

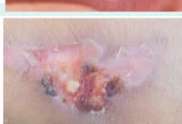

FISSURE Linear breaks extending to the dermis		
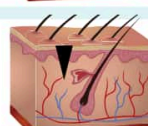

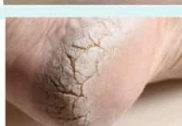

SCALE White flakes due to increased cell turnover		
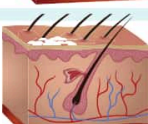

SCAR Replacement of normal tissue with fibrous tissue		



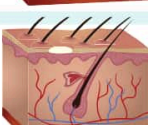

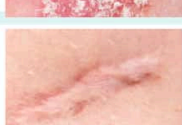

LifePathdoc

You may start seeing them in your 30s and 40s, and get even more of them as you age. If one transforms dark brown or black, inform your medical professional so they can make certain it's not skin cancer. In many cases, you won't need treatment for cherry hemangiomas unless they're inflamed or bleed. If you don't such as exactly how they look, talk with your doctor concerning removing them. Patients may explain a tough mole or uncommon scar and are often worried regarding the possibility of skin cancer cells. Although dermatofibromas are usually asymptomatic, itching and pain are often noted. Sometimes a skin biopsy will certainly be carried out if your physician has any kind of doubt regarding the diagnosis. Just like any surgical therapy, it is necessary to take into consideration the benefits as well as threats such as scarring. An appointment with your doctor can assist you to determine whether to get rid of a dermatofibroma.

